



PATIENT PRESENTING CLINICAL SIGNS

Philly Abel History: Chronic GI tract disease.

SPECIES Physical Examination: N/A.

Canine Urinalysis: N/A.

CBC: N/A.

BREED Serum Biochemistry: Normal.

Labrador Radiographic Findings: Normal.

SEX ULTRASONOGRAPHIC EXAMINATION OF THE ABDOMEN

MN *Urinary System*

Age Full urinary bladder with a normal thickness and appearance of the wall. Normal anechoic urine with no sediment or uroliths evident.

6 years Normal trigone area, proximal urethra (1 cm), and iliac blood vessels.

WEIGHT Normal iliac lymph nodes (2.7 cm). Ureters not visualized.

85 # Normal renal size (left 6.6 cm, right 6.7 cm), echogenic appearance, cortico-medullary differentiation, pelvis, and capsule.

INTERPRETED BY *Reproductive System*

Remo Lobetti, BVSc, MMedVet (Med), PhD, Dipl. ECVIM Small hypoechogenic prostate (1.6 cm).

IMAGING PERFORMED BY *Adrenal Glands*

Sonya Myers, DVM Normal shape, echogenic appearance, position, and size. Left 0.6/0.5 cm, right 0.56/0.46 cm.

HOSPITAL NAME *Spleen*

Lake Emma Animal Hospital Normal size (2.8 cm) and echogenic appearance. Smooth homogenous parenchyma, regular curvilinear capsule, and normal vasculature. No evidence of inflammatory, neoplastic, infarction, or infiltrative changes noted.

REFERRING VET *Liver*

Dr Hecker Normal size, echogenic appearance, portal markings, and regular curvilinear capsule. No nodules or masses evident.

INVOICE *Gall bladder*

304040 Full containing normal anechoic bile. Normal thickness and appearance of the wall. Normal bile duct (0.3 cm).

DATE

3/22/23



PATIENT

Gastrointestinal

Philly Abel

Thickening of the stomach (0.74 cm), duodenum (0.59 cm) and jejunum (0.52 cm) with no loss of layering or distension of the lumen. Normal appearance of the ileo-cecal junction and colon with no loss of layering and normal wall thickness (colon 0.19 cm).

SPECIES

Canine

Pancreas

BREED

Labrador

Normal size (left 1.1 cm, right 1.7 cm) and echogenic appearance. Regular capsule. Normal echogenic appearance of the mesentery and fat surrounding the pancreas.

SEX

Normal mesenteric lymph nodes (0.4 x 1.9 cm).

MN

No ascites evident.

Age

ULTRASONOGRAPHIC FINDINGS

6 years

Primary Findings:

- Gastroenteropathy.

WEIGHT

85 #

Secondary Findings:

- None.

INTERPRETED BY

Remo Lobetti, BVSc,
MMedVet (Med), PhD, Dipl.
ECVIM

INTERPRETATION OF THE FINDINGS & FURTHER RECOMMENDATIONS

Etiologies for the gastroenteropathy would be parasitic enteritis, inflammatory bowel disease, *Helicobacter* gastritis, ulcerative disease, dietary hypersensitivity, and emerging lymphoma.

IMAGING PERFORMED BY

Sonya Myers, DVM

Further assessment would be fecal analyses, cobalamin assay, and endoscopy of the upper GI tract with biopsies.

HOSPITAL NAME

Specific therapy would be dependent on an etiological diagnosis.

Lake Emma Animal Hospital

REFERRING VET

Dr Hecker

INVOICE

304040

DATE

3/22/23



PATIENT **IMAGES**
 Philly Abel **Stomach**

SPECIES
 Canine

BREED
 Labrador

SEX
 MN

Age
 6 years

WEIGHT
 85 #



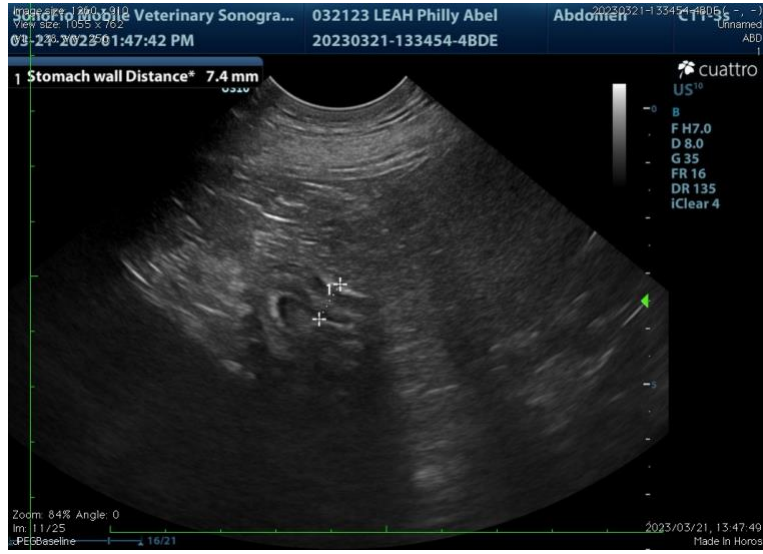

Duodenum

INTERPRETED BY

Remo Lobetti, BVSc,
 MMedVet (Med), PhD, Dipl.
 ECVIM

IMAGING PERFORMED BY

Sonya Myers, DVM

HOSPITAL NAME

Lake Emma Animal Hospital

REFERRING VET

Dr Hecker



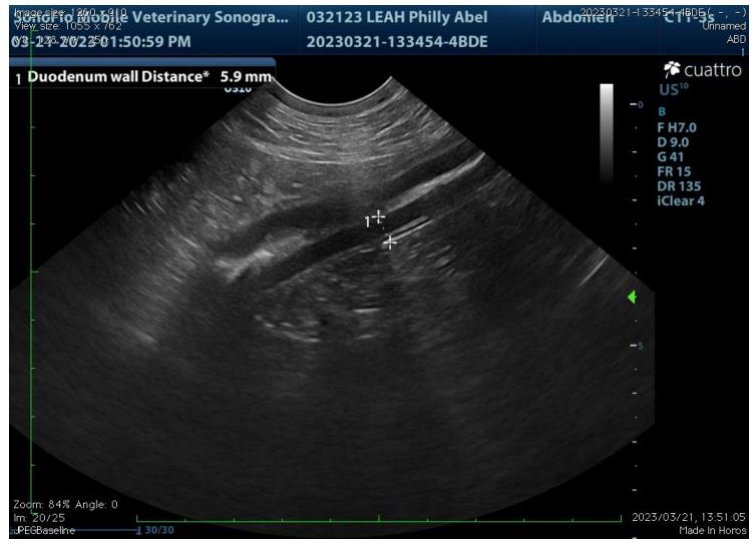

INVOICE

304040

DATE

3/22/23

The information and recommendations provided are based on the images presented by the referring veterinarian. No evaluation can be communicated regarding pathology that was not visible in the image/video clips provided.

Thank you for this referral. If the clinical or image interpretation does not parallel your findings or if I can be of any further assistance, please contact me.

Remo Lobetti, BVSc, MMedVet (Med), PhD, Dipl. ECVIM (Internal Medicine)
rlobetti@mweb.co.za